

# Ultrastructure of the May-Hegglin Anomaly

Pages with reference to book, From 224 To 226

Tariq Siddiqui ( Department of Medicine, Aga Khan University Hospital, Karachi. )

## Abstract

Ultrastructural features of the leucocytes in two patients suffering from the May-Hegglin anomaly were studied using electron microscopy. In both the cases, electron dense material parallel to the long axis of the inclusions were noted. Platelet ultrastructure was normal. A review of the literature indicates that the May-Hegglin anomaly is a heterogenous condition both ultrastructurally and clinically (JPMA 47:224, 1997).

## Introduction

The May-Hegglin anomaly is an autosomal dominant disorder. Morphologically, it is characterized by basophilic leucocyte inclusions, giant platelets and an associated thrombocytopenia which is usually moderate in nature. Clinically the May-Hegglin anomaly is associated with a variable but often a mild bleeding disturbance<sup>1</sup>. Because the disorder is rare, it is easy to overlook the diagnosis. Nevertheless, even when the diagnosis is suspected the clinician must be careful to exclude other related but similar conditions which nevertheless are distinct from the May-Hegglin anomaly<sup>2</sup>. A useful investigation in this regard is to evaluate the ultrastructure of the leucocyte and the platelets by Electron microscopy. However, the information in this regard is quite limited in the literature to a few publications. This paper is a description of the ultrastructural features of the May-Hegglin anomaly in two cases seen at the University Hospital of Jacksonville in Florida USA. One of these cases has been the subject of a previous report<sup>3</sup>. It is hoped that this ultrastructural description will add to the literature on the subject.

## Materials and Methods

Peripheral blood samples of the two patients who had the May-Hegglin anomaly diagnosed on light microscopy were prepared for ultrastructural observation. Preparation involved creating buffy coats which were fixed with Trumps fixative<sup>4</sup>. These were then post-fixed in 2% osmium tetroxide and embedded in a low epoxy embedding medium as reported by Spurr<sup>5</sup>. Semi-thin sections at 0.5 microns were cut for light microscopy and were stained with toluidine blue. Ultra-thin sections were cut on a Reichert Jung ultracut E microtome, collected on copper grids and stained with lead citrate and uranyl acetate. Finally, the sections were examined and photographed with a Zeiss 9 electron microscope.

## Results

Light microscopy revealed the classical Dohic bodies in the leucocytes (Figure 1 and 2)

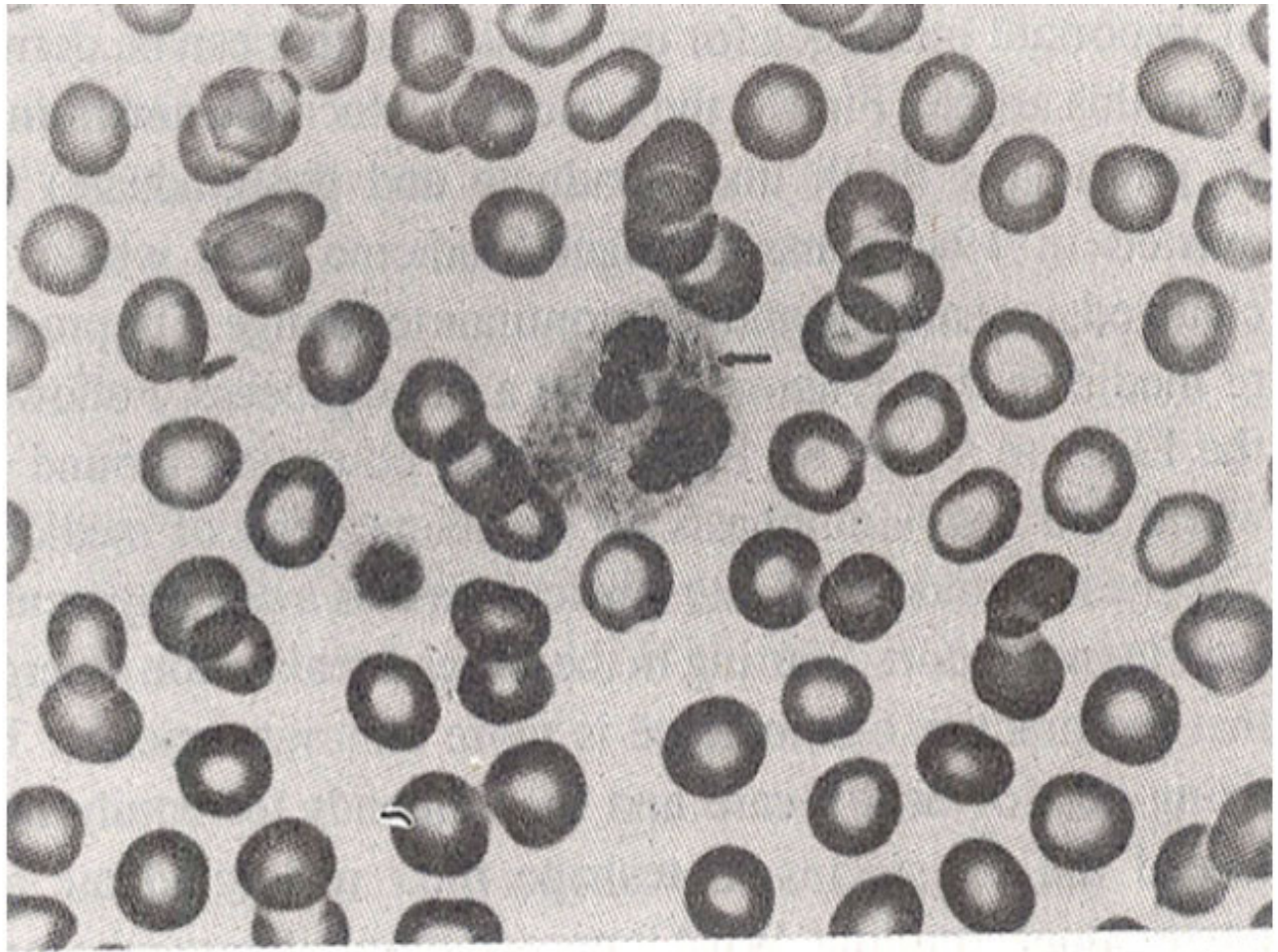

Figure 1. Wrights stain showing intracytoplasmic leucocyte inclusions and large platelets.



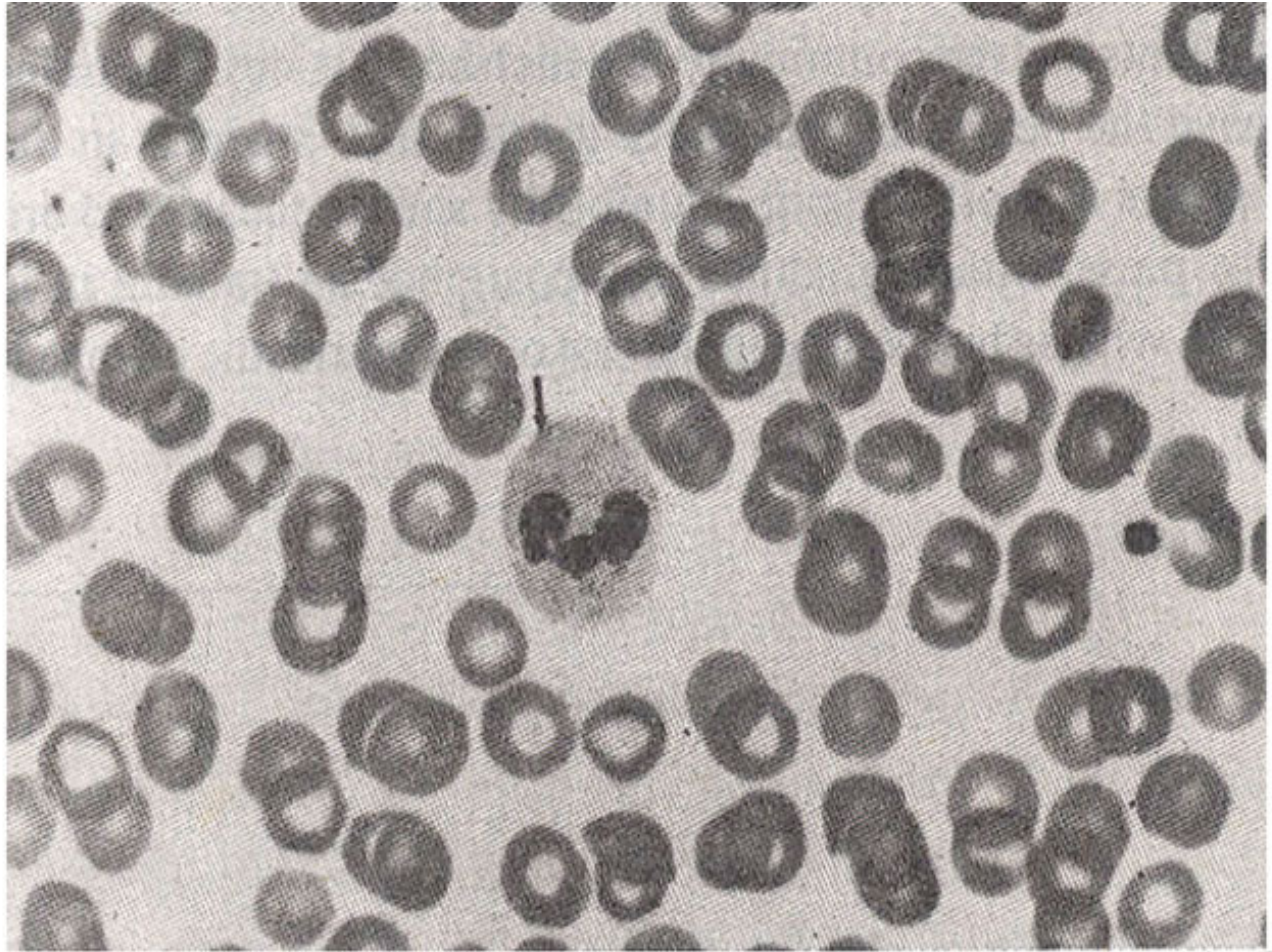

**Figure 2. Wrights stain showing intracytoplasmic leucocyte inclusions and large platelets.** along with giant platelets in both the cases. Semi-thin sections identified similar inclusions. On ultrastructural examination (Figure 3 and 4)

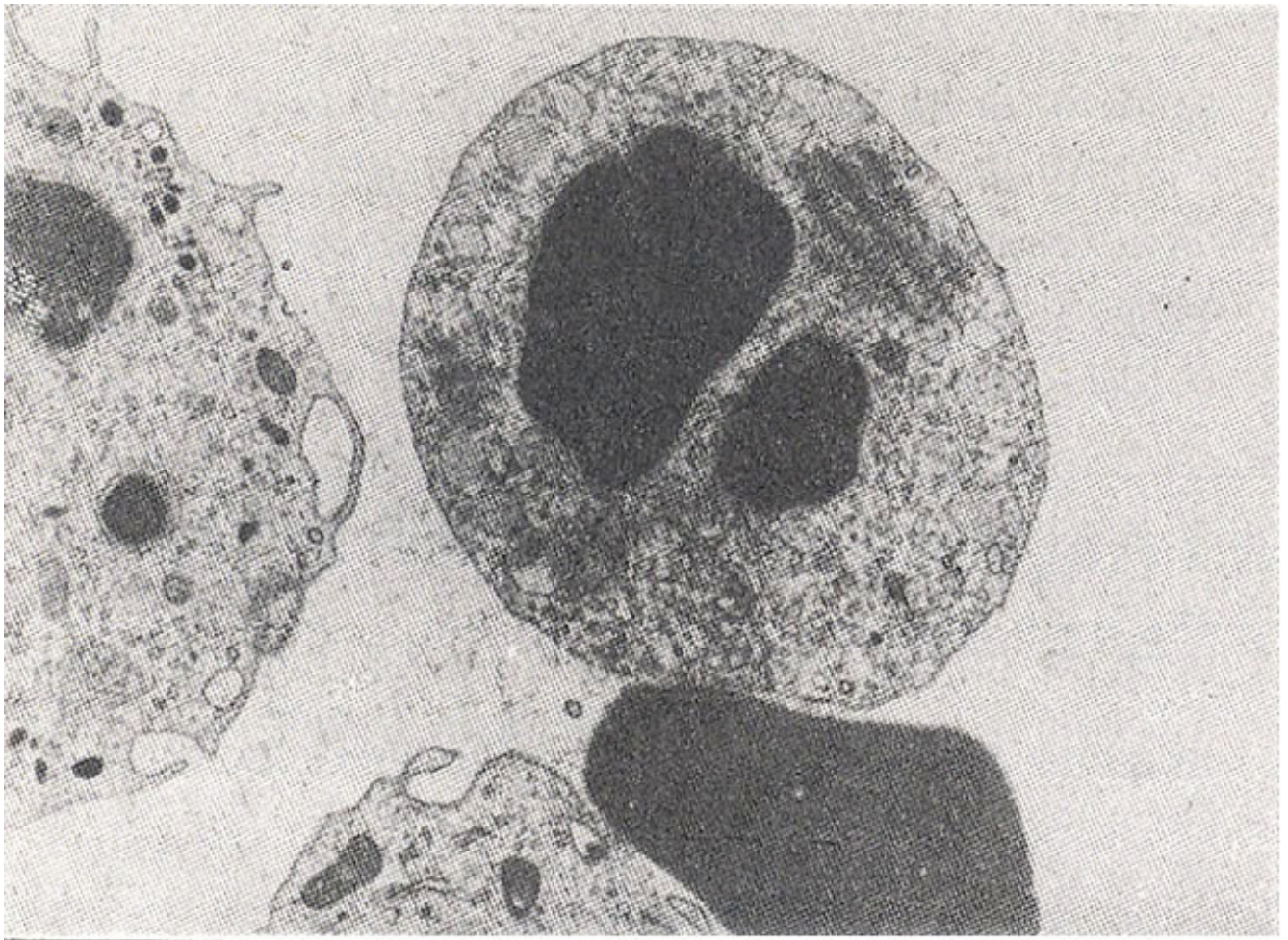

Figure 3. Electron microscopy showing the parallel bar inclusions in the leucocytes.



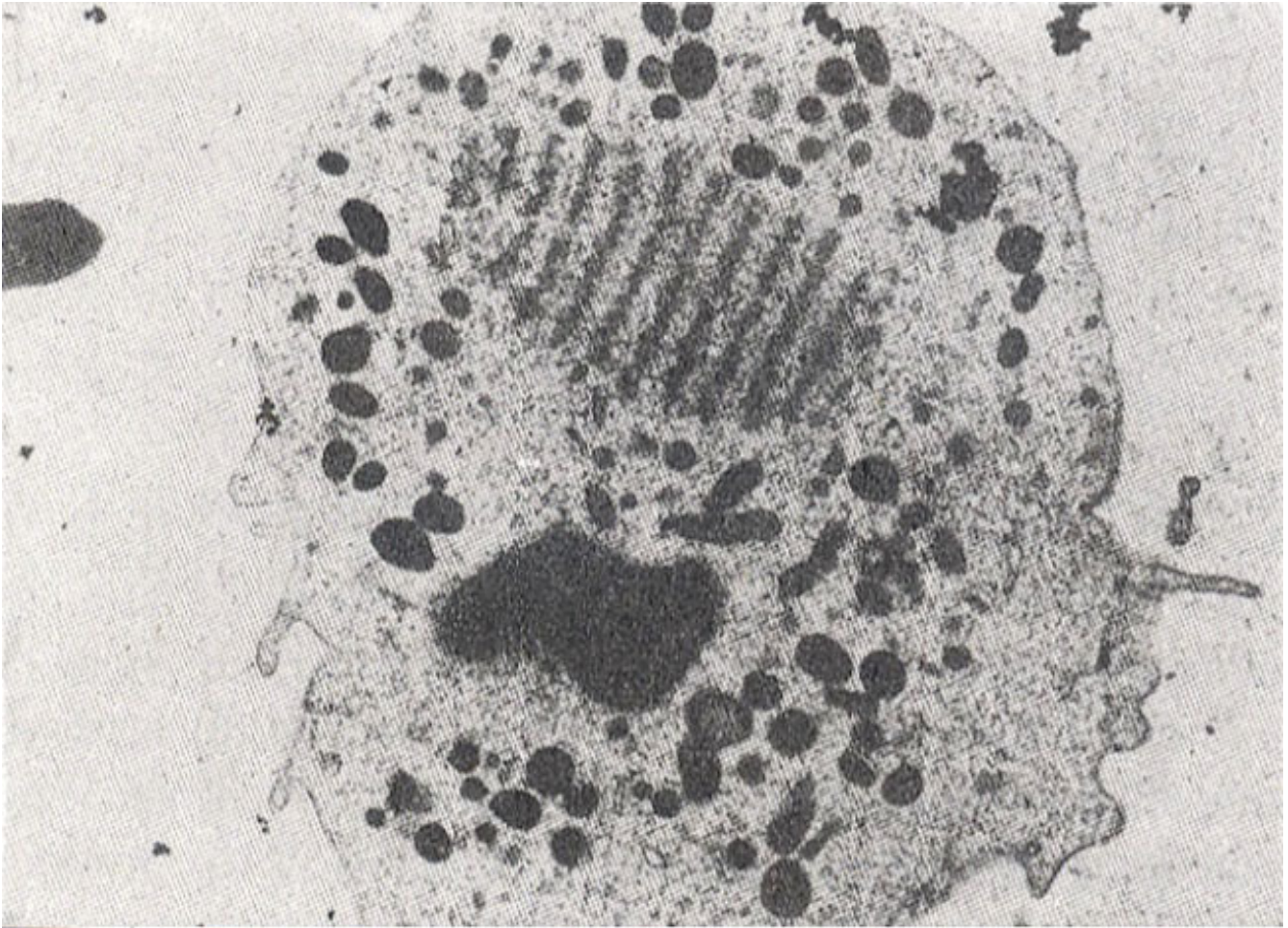

**Figure 4. Electron microscopy showing the parallel bar inclusions in the leucocytes.**

in both the cases, neutrophilic inclusions were  $2 \times 0.5$  microns upto  $2.8 \times 1.5$  microns depending on the plane of the section. The inclusions did not appear to be membrane bound and had an ovoid appearance. Bars of electron dense material parallel to each other but perpendicular to the long axis of the inclusions were noted and the bars were approximately 100 nm wide with a periodicity of 263 nm. When the cell was examined in a different plane of section, the electron dense bars could be seen but were not as well organized. In some other plane of section the dense bars and segments of the rough endoplasmic reticulum could be seen. Ultrastructural examination of the platelets was normal.

## **Discussion**

The May-Hegglin anomaly belongs to a family of hereditary macrothrombocytopenias<sup>6</sup>. This group consists of Fechtner's syndrome which has nephritis, congenital cataracts, deafness with the hematologic findings of macrothrombocytes and leucocyte inclusions<sup>7</sup>. The inclusion bodies consist of dispersed filaments, ribosomes and some segments of rough and smooth endoplasmic reticulum. The recently described Sebastian syndrome by Grienacher has all the hematologic hallmarks of Fechtner's syndrome but none of the clinical findings e.g., nephritis and deafness<sup>8</sup>. There are only a few studies which have described the ultrastructural features of the May-Hegglin anomaly. By contrast many reports have stressed the clinical spectrum of this disease and its association with other entities<sup>9-11</sup>. In general, the reports have suggested that the platelet membrane in the May Hegglin anomaly is normal

ultrastructurally<sup>12</sup>, but the leucocyte inclusions have distinctive characteristics. Jordan (1964)<sup>13</sup> and Cawley (1971)<sup>14</sup> were the first to describe the ultrastructural features of the leucocyte inclusions. These, they described as parallel in 5-20 nm in diameter that ran length wise and had associated 15-20 nm granules. Certain other inclusions were also described in 1971 by Jenis<sup>15</sup> which were structurally somewhat different from the descriptions of Jordan and Cawley. These latter inclusions were highly organized paracrystalline array and were surrounded by endoplasmic reticulum. It was felt that the latter changes were similar to single standard depolymerised ribonucleic acid and thus implied an origin from the rough endoplasmic reticulum. The ultrastructural features of the two current cases of this present report resemble to some degree, the features described by Hamilton et al<sup>16</sup>. In their cases, a parallel bar arrangement of the leucocyte inclusions were the main features along with a slightly skewed arrangement. By contrast, in our cases the bars were perpendicular to the long axis of the inclusions. Recently, a report has described a case of the May-Hegglin anomaly where the inclusions had a haphazard dot like arrangement but not a spindle like appearance<sup>17</sup>. It is now generally agreed that the leucocyte inclusions in the May-Hegglin anomaly represent ribonucleic acid. The platelets in the May-Hegglin anomaly has generally been reported to have a normal ultrastructure. It appears then that the May-Hegglin Anomaly is more heterogeneous than previously believed. This diversity appears to be a feature of both its ultrastructure and a number of recently described clinical features<sup>9-11</sup>.

## Acknowledgements

I would like to thank Mt Salim Abdul Sultan Kerai and Mr. Sulaiman S. Gilani for the preparation of this article.

## References

1. Oski, F.A., Naiman, J.L., Allen, D.M. et al. Leukocytic inclusions: Dohic Bodies associated with platelet abnormality (The May-Hegglin Anomaly) Report of a family and review of the literature. *Blood*, 1962;20:657-667.
2. Greinacher, A., Bux, J., Kiefel, V. et al. A rare cause of thrombocytopenia (The May-Hegglin Anomaly). *Eur. J. Pediatr.*, 1992; 151:668-71.
3. Siddiqui, T., Lammert, N., Daner, P. et al. Immune thrombocytopenia and May-Hegglin anomaly during pregnancy. *J. Fla. Med. Assoc.* 1991;78:88-92.
4. McDowell, EM and Trump, B.F. Histologic fixatives suitable for diagnostic light and electron microscopy. *Arch. Pathol. Lab. Med.*, 1976; 100:405-414.
5. Spurr, A.R. A low viscosity epoxy embedding medium for electron microscopy. *Ultrastruct. Res.*, 1969;26:31-43.
6. Greinacher, A. and Mueller-Eckhardt, C. Hereditary types of thrombocytopenia with giant platelets and inclusion bodies in the leukocytes. *Blut.*, 1989;60:53-60.
7. Peterson, LC., Rao, K. V., Crosson, J.T. et al. Fehner syndrome - A variant of Alport's syndrome with leukocyte inclusions and macrothrombocytopenia. *Blood*, 1985;65:397-406.
8. Greinacher, A., Nieuwenhuis, H.K. and White, J.G. Sebastian platelet syndrome: A new variant of hereditary macrothrombocytopenia with leukocyte inclusions. *Blut.*, 1990;61:282-8.
9. Fujita, Y., Fujii, T. and Nishio, A. Familial case of May-Hegglin anomaly associated with familial spastic paraplegia. *Am. J. Hematol.*, 1990;35:219-21.
10. McDunn, S., Hartz, W., Tsao, C. et al. Coronary thrombosis in a patient with May-Hegglin anomaly. *Am. J. Clin. Pathol.*, 1991;95:715-718.
11. Nel, N., Van-Rensburg, B.W., Du-Plessis, L. et al. Coincidental finding of May-Hegglin anomaly in

a patient with end-stage renal failure. *Am.Hematol.*, 1992;40:2 16-221.

12. Lusher, 3M., Schneider, J., Mizukami. I. et al. The May-Hegglin anomaly. Platelet function, ultrastructure and chromosome studies. *Blood*, 1968;32:950-961.

13. Jordan, S.W. and Larsen, WE. Ultrastructural studies of the May- Hegglin anomaly. *Blood*, 1965;25:921-932.

14. Cawley. J.C. and Hayhoc, F.G,J. The inclusions of the May.Hegglin Anomaly and Dohle Bodies of infection: An ultrastructural comparison. *Br.J. Hematol.*, 1972;22:491-496.

15. Jenis, E.H., Takeuchi, A., Dillon, D.E. et al. The May-Hegglin anomaly: Ultrastructure of the granulocytic inclusion. *Am. J. Clin, Pathol.*, 1971,55:187-196.

16. Hamilton, R:W., Shaikh, B.S., Ottie, J.N. et al. Platelet function, ultrastructure and survival in the May-Hegglin anomaly. *Am. J. Clin. Pathol.*, 1980;74:663-668.

17. Tsoi, W.C., Yuen,P.M.,Tsang,S.S.et al. A morphologic variant of May-Hegglin anomaly in a Chinese girl. *Pathology*, 1994.26:53-55.